Answer Guide

BONES OF THE SKULL

ANTERIOR (FRONT) VIEW



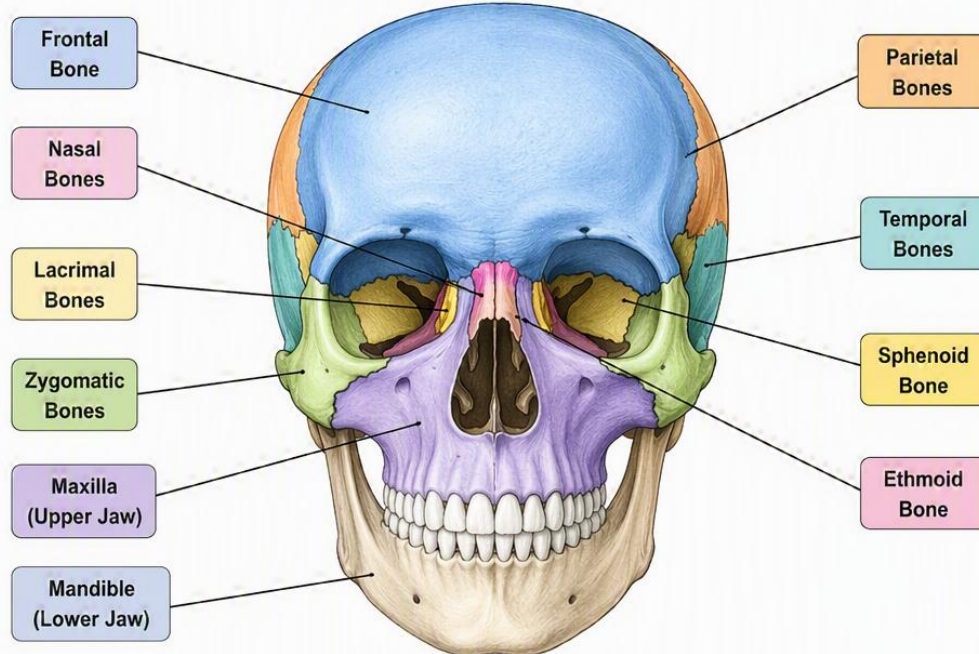

LATERAL (SIDE) VIEW



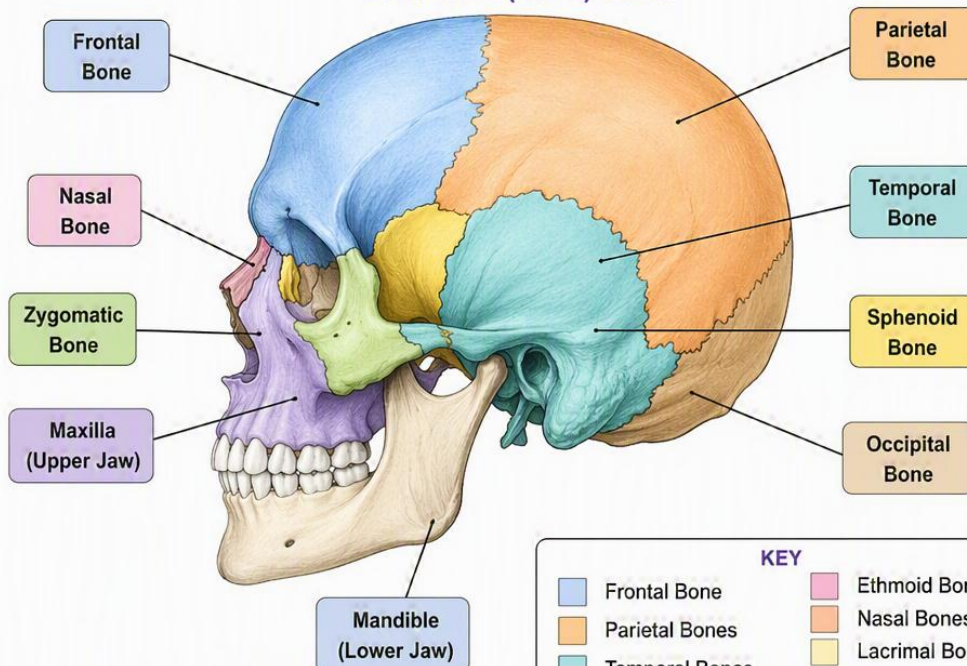

KEY

Frontal Bone	Ethmoid Bone
Parietal Bones	Nasal Bones
Temporal Bones	Lacrimal Bones
Occipital Bone	Zygomatic Bones
Sphenoid Bone	Maxilla
	Mandible